**Nares**

**Nictitating membrane**

**Tympanum**



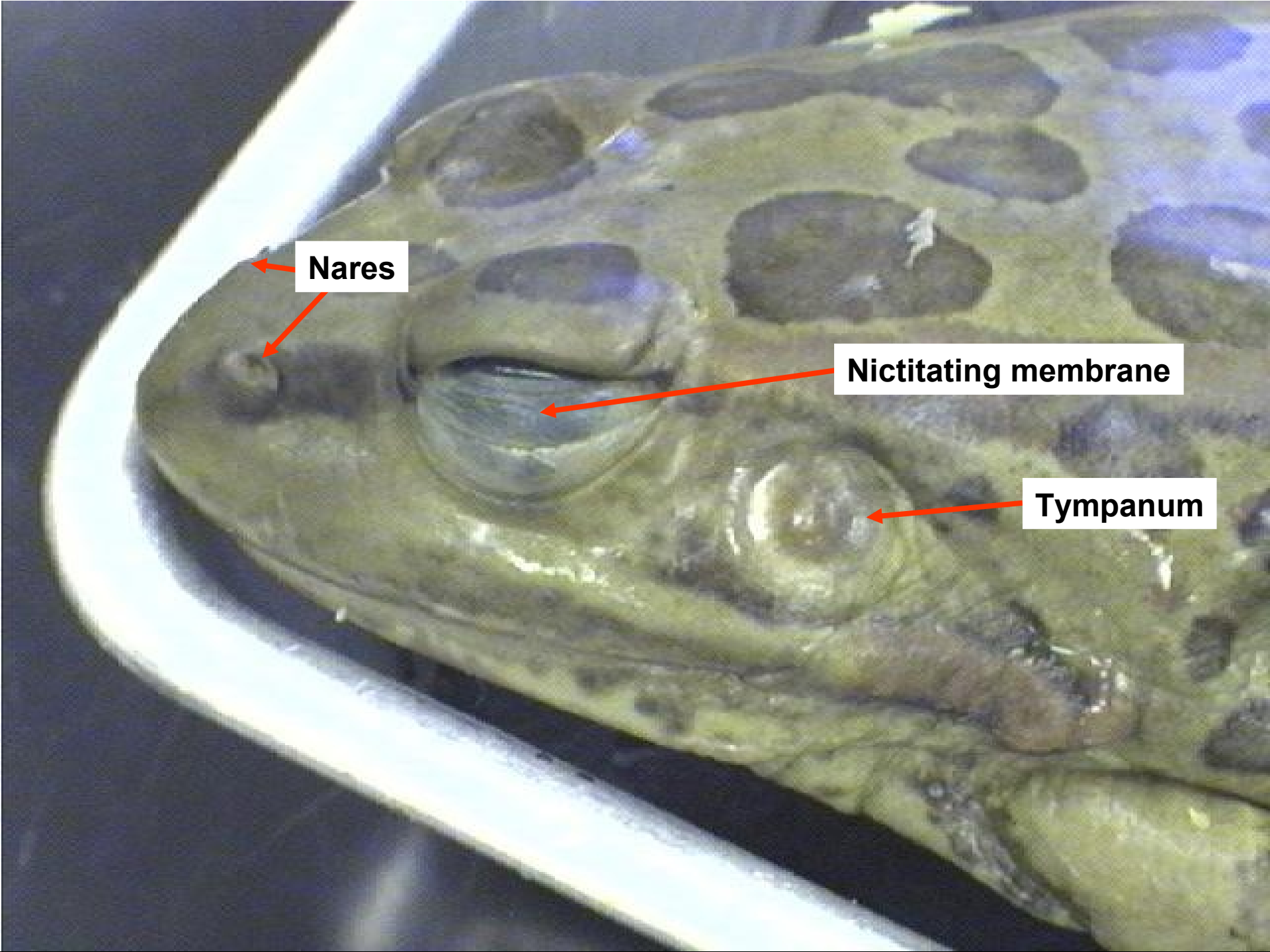

**Vomerine Teeth**

**Eustachian Tubes**

**Entrance to Esophagus**

**Glottis**

**Tongue**



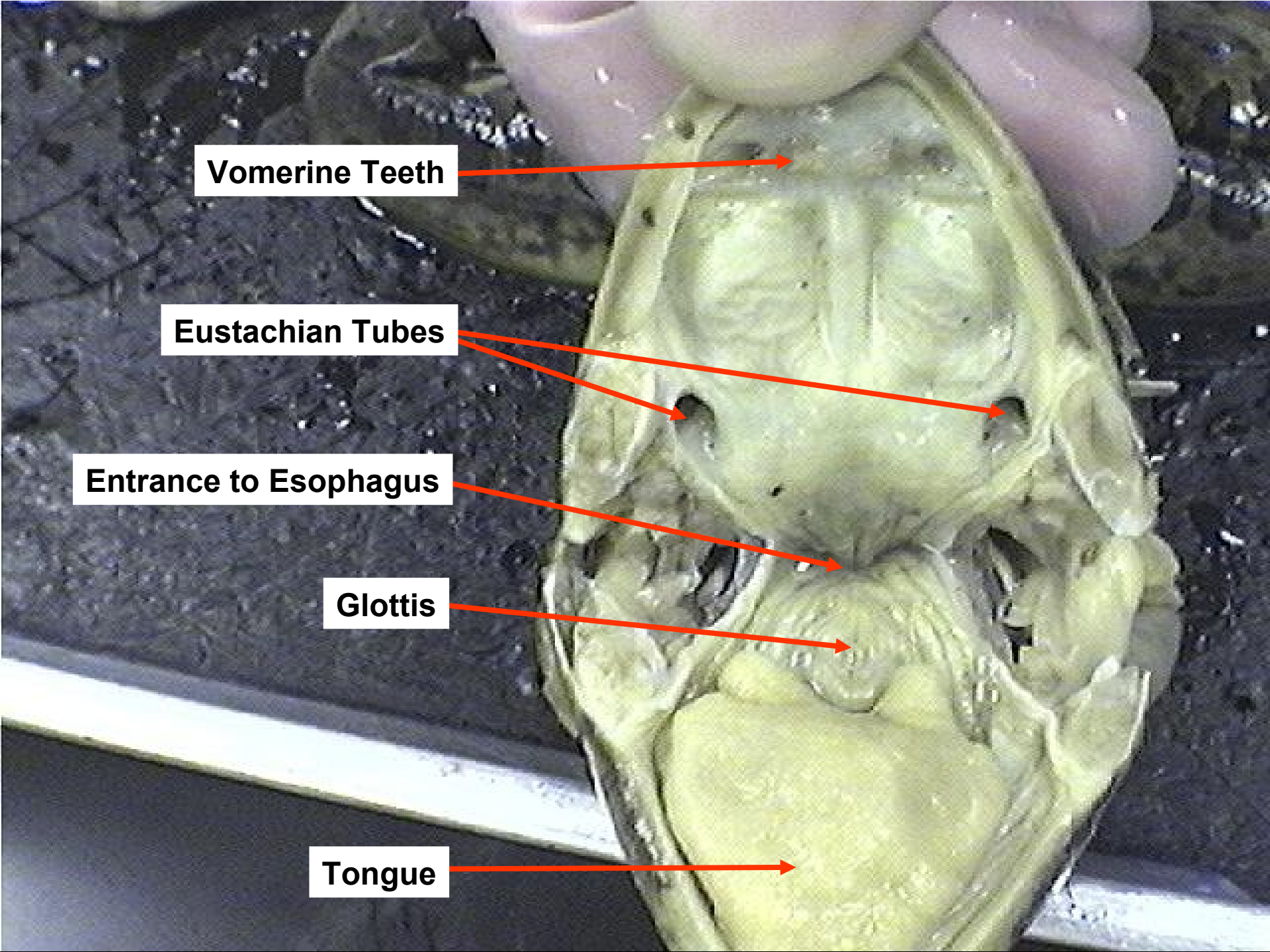

**Abdominal vein**





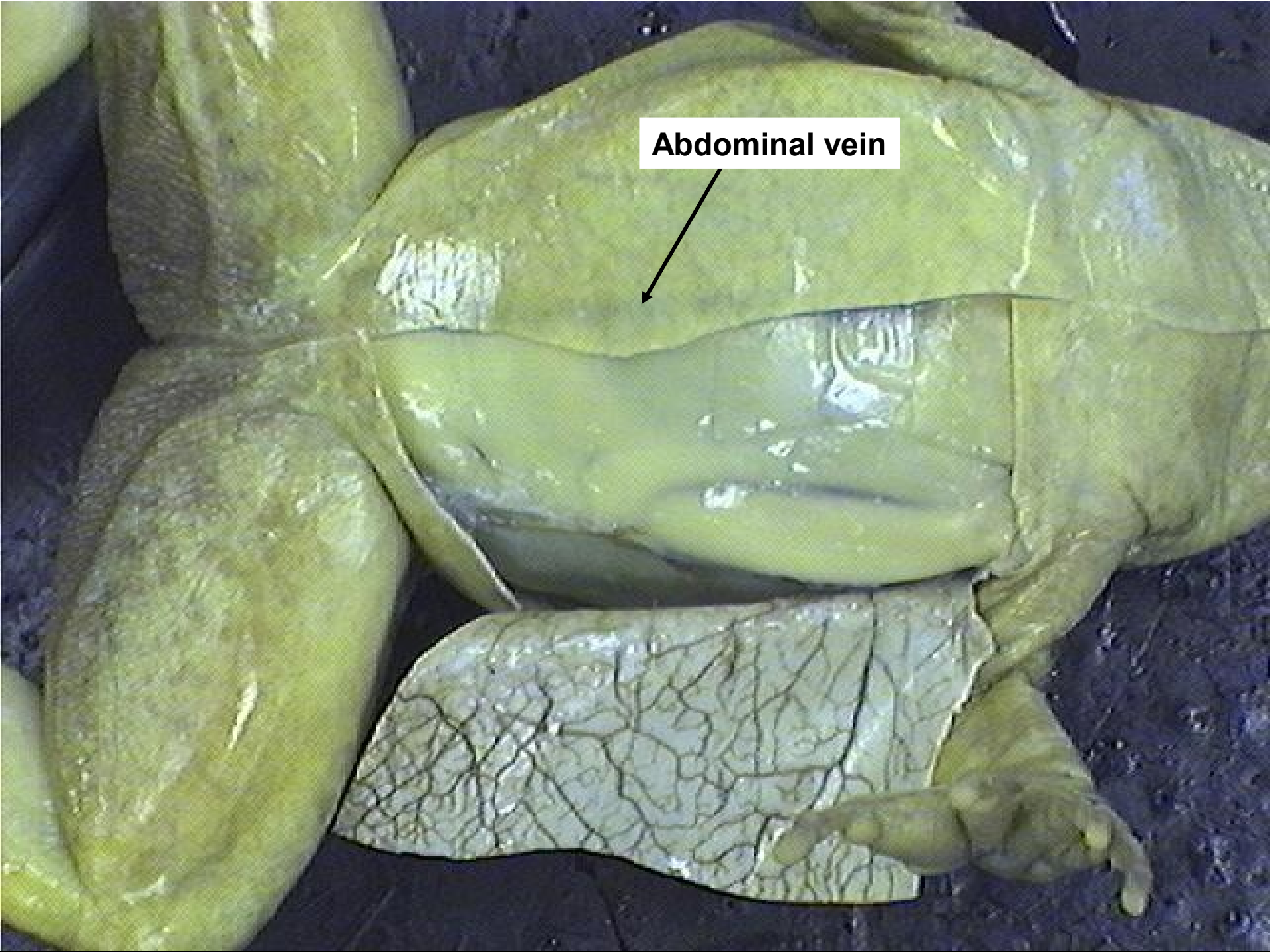

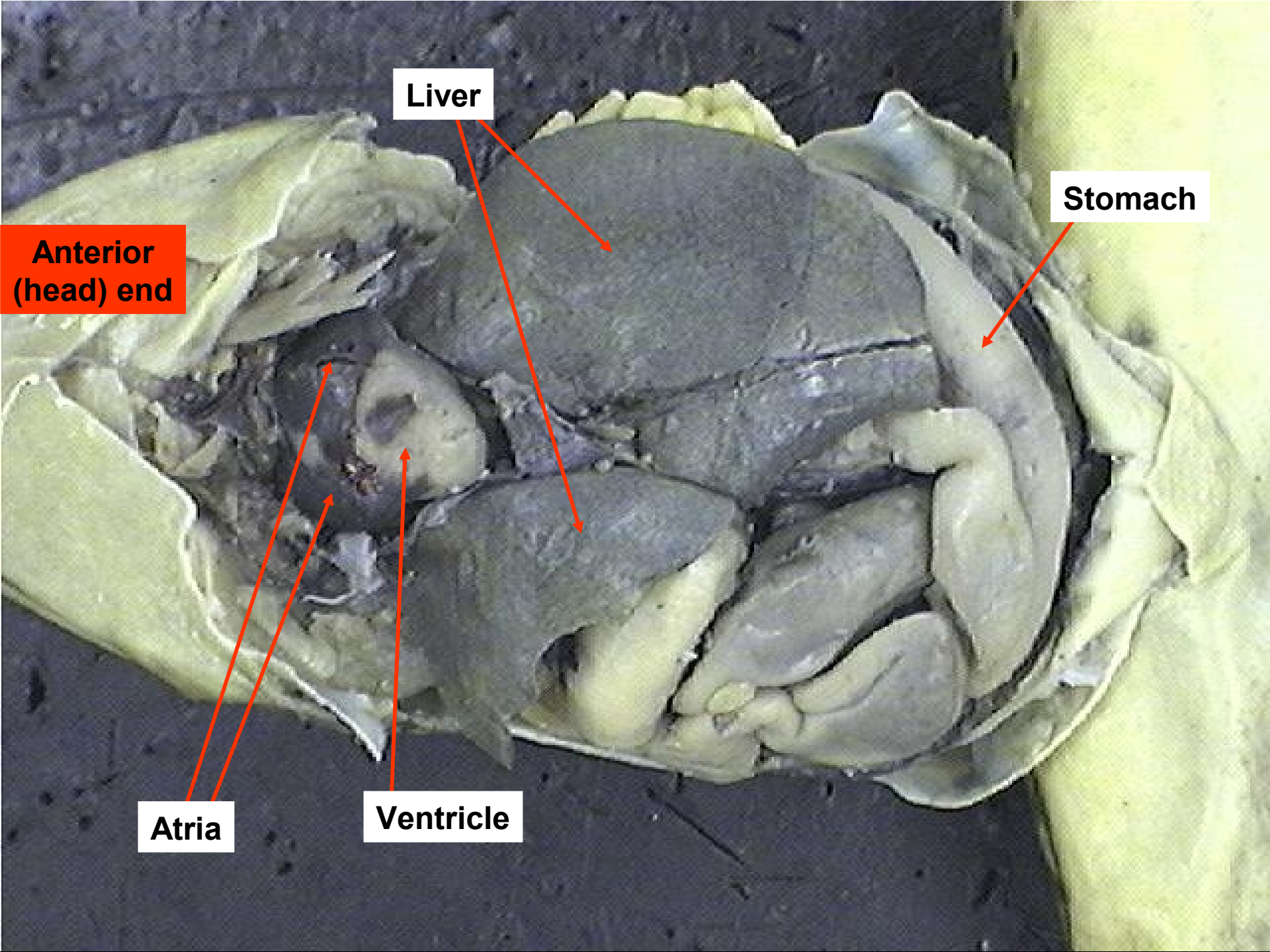

**Liver**

**Stomach**

**Anterior  
(head) end**

**Atria**

**Ventricle**



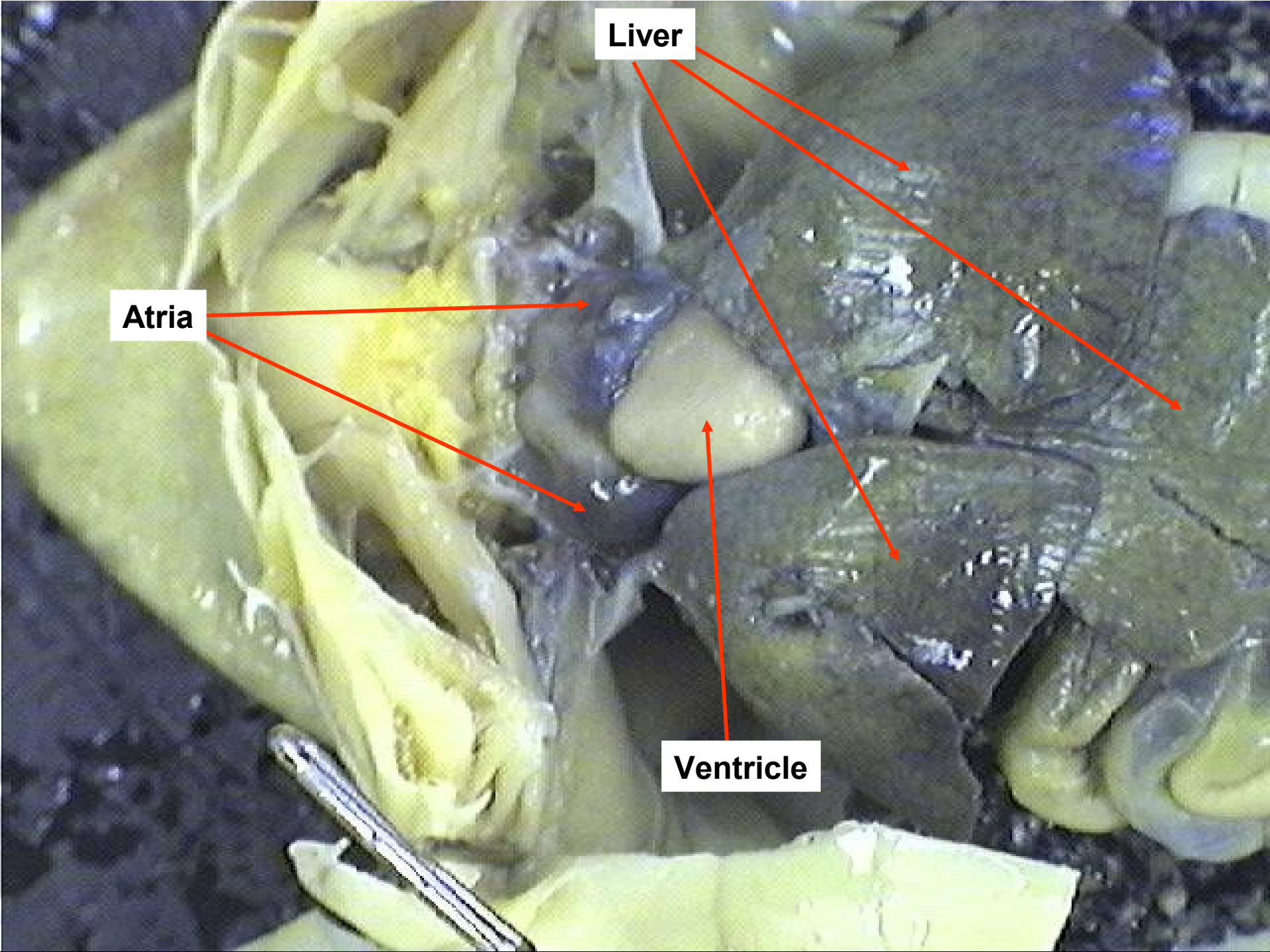

**Liver**

**Atria**

**Ventricle**

**Small  
Intestine**

**Liver**

**Stomach**

**Lung**



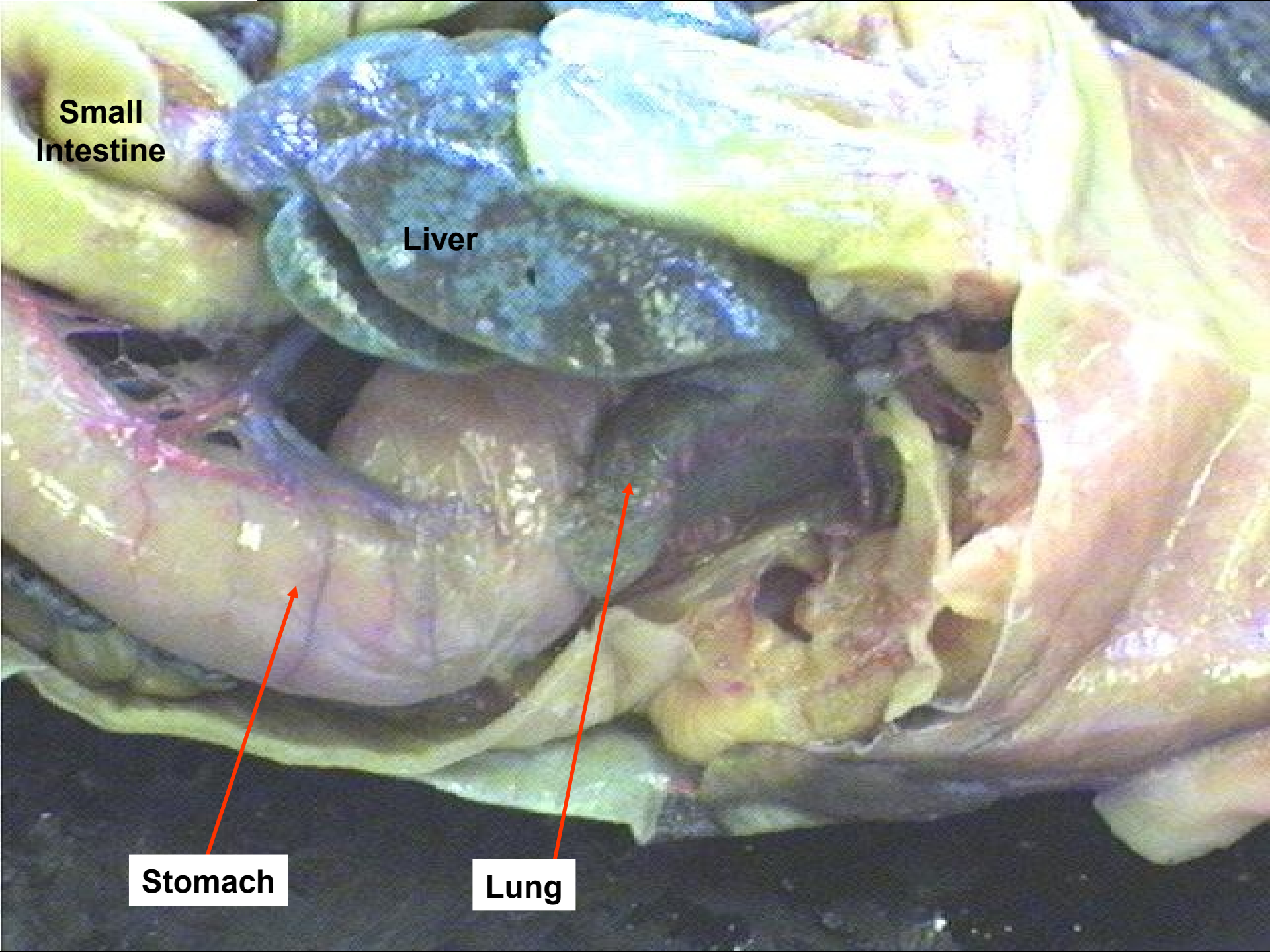

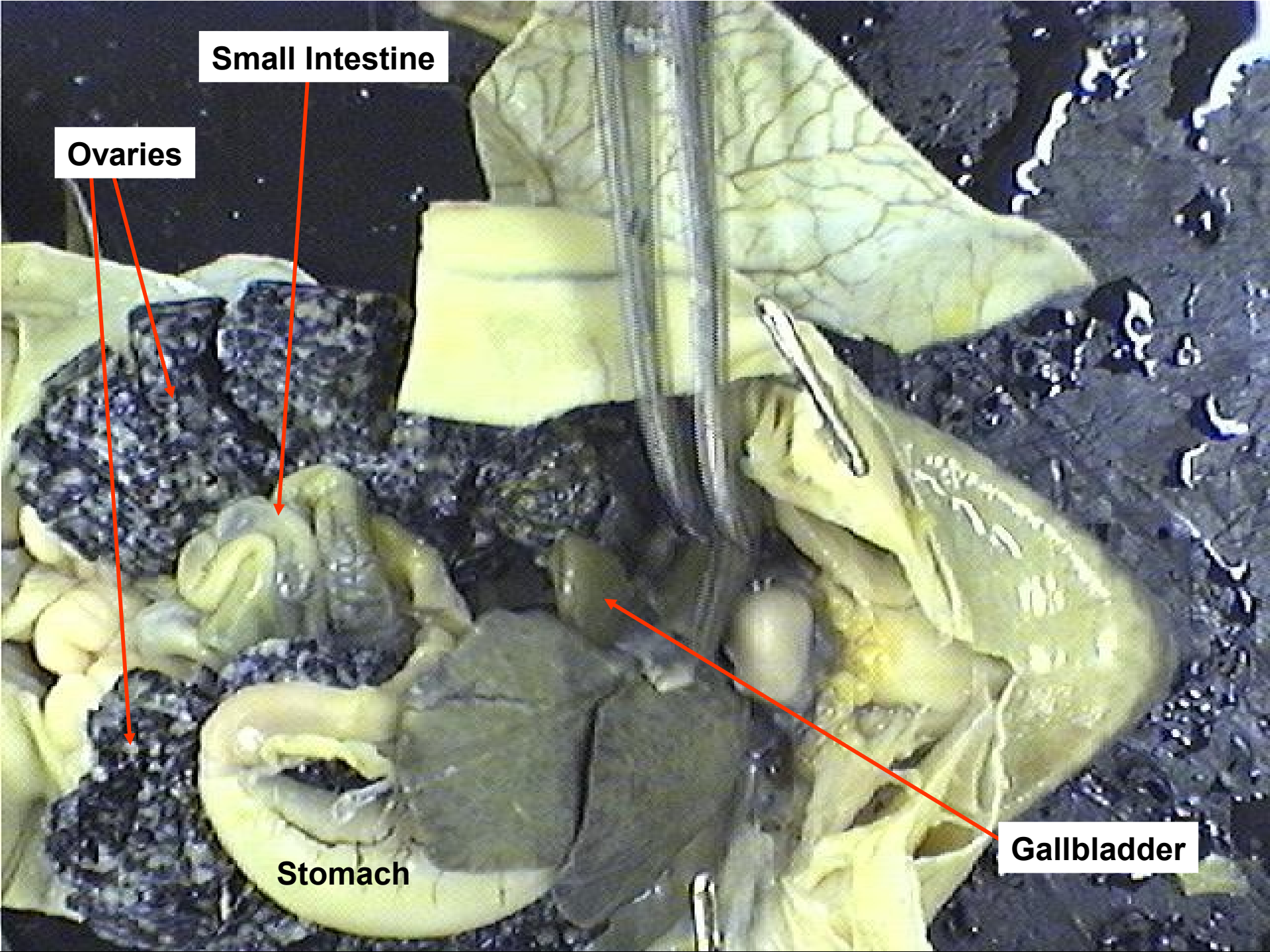

**Small Intestine**

**Ovaries**

**Stomach**

**Gallbladder**



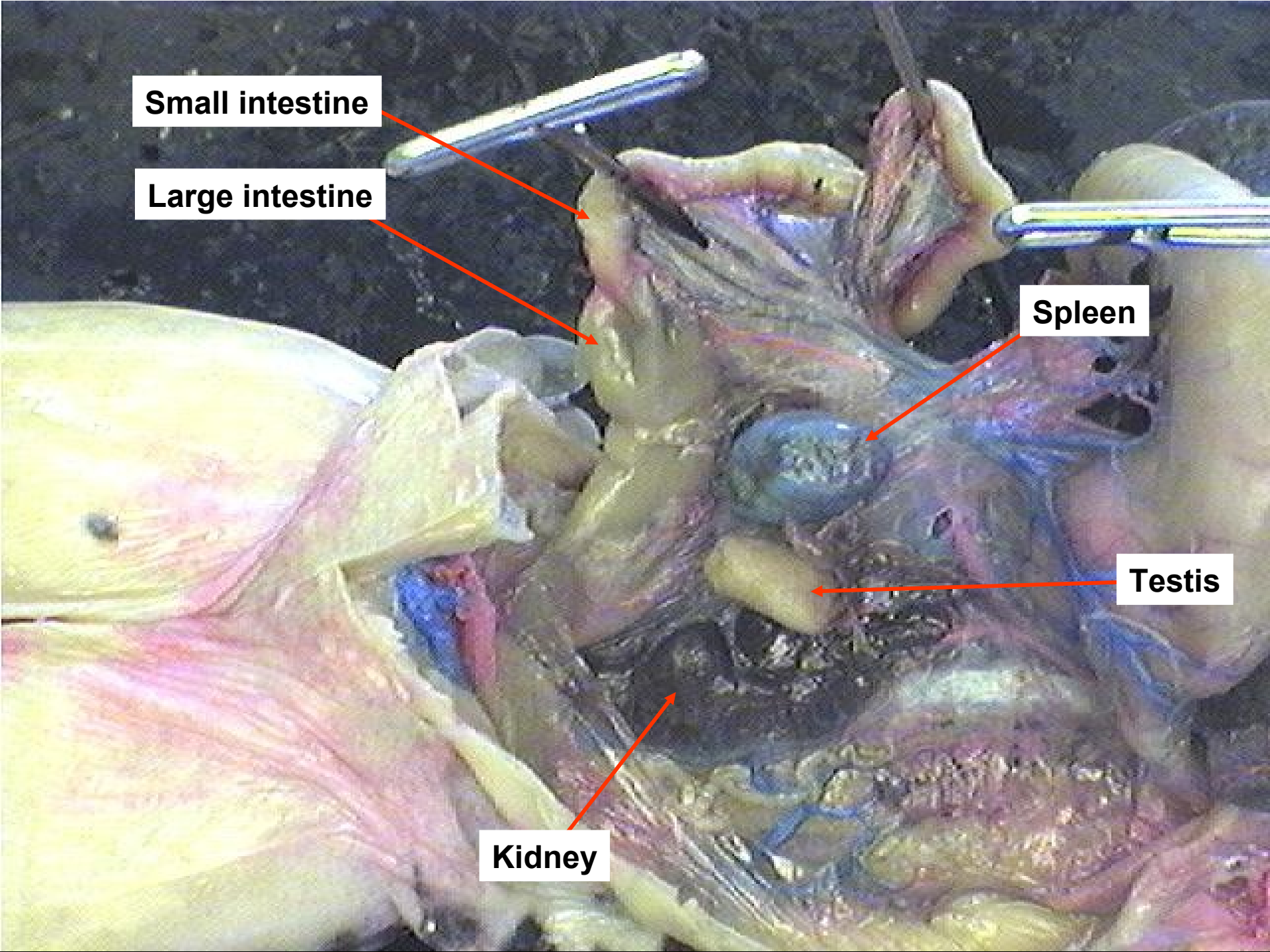

**Small intestine**

**Large intestine**

**Spleen**

**Testis**

**Kidney**

**Mesonephric duct**

**Fat bodies**

**Kidneys**

**Testes**

**Lung**





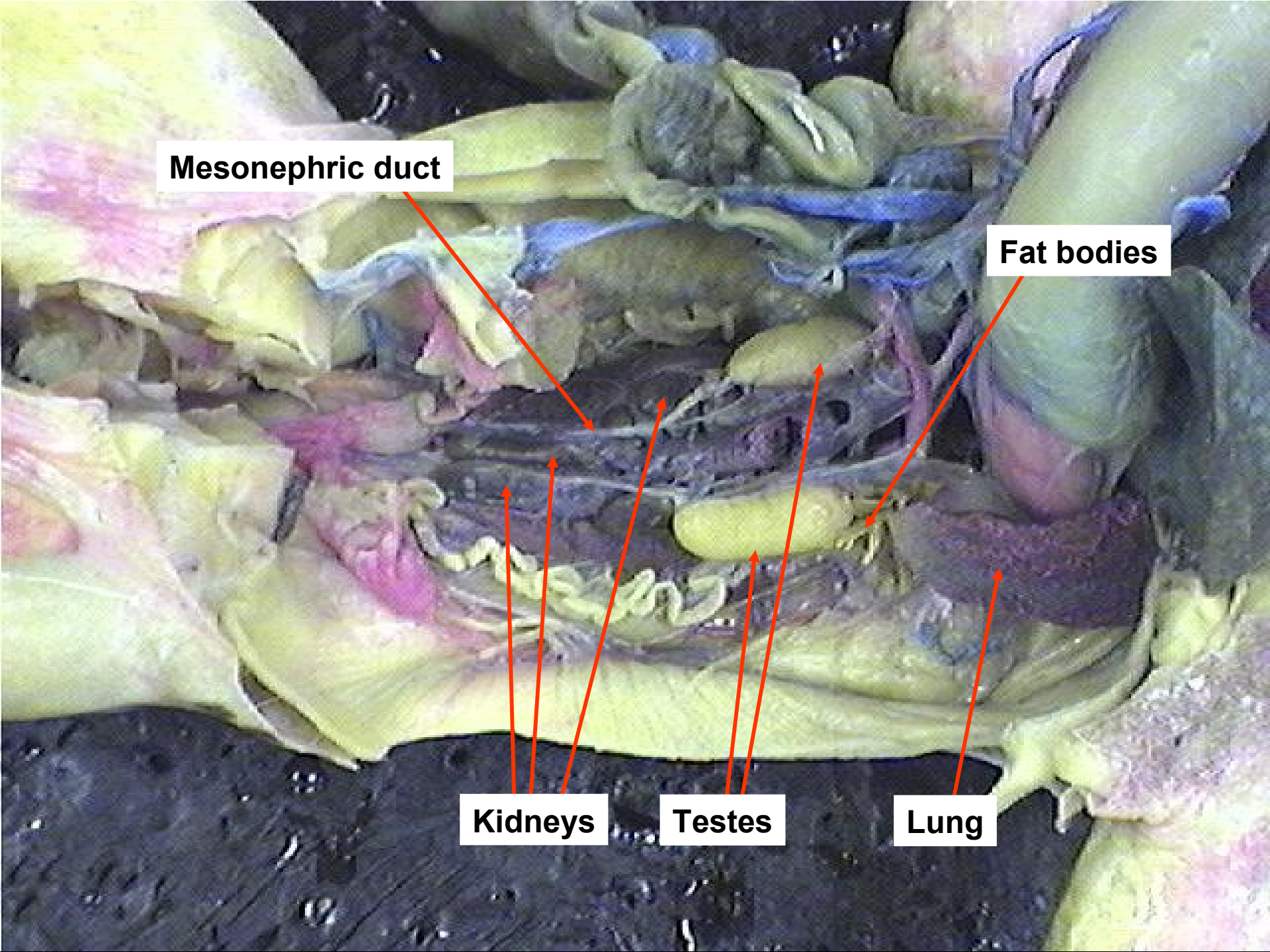

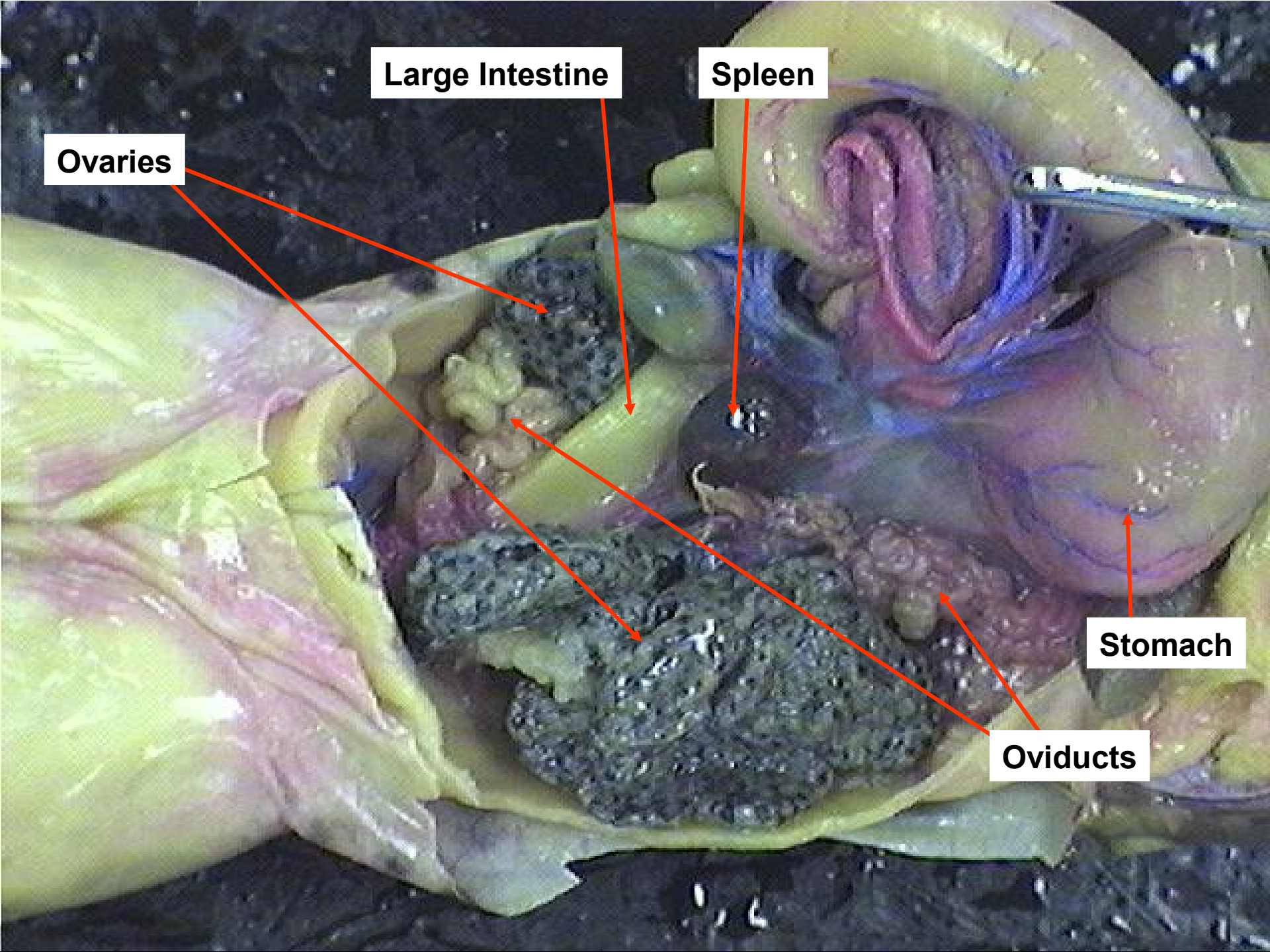

**Large Intestine**

**Spleen**

**Ovaries**

**Stomach**

**Oviducts**

Ovary

Oviduct



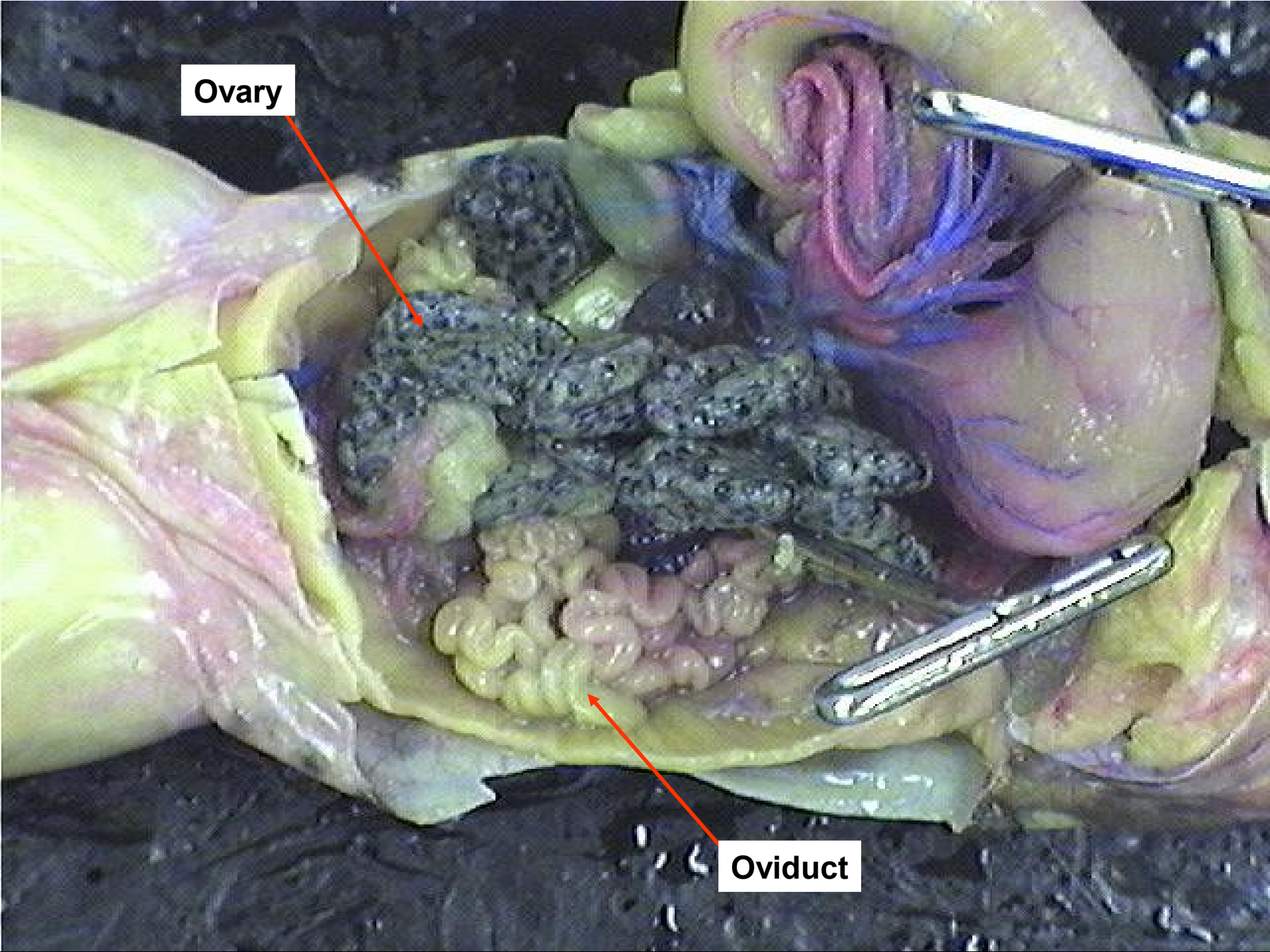

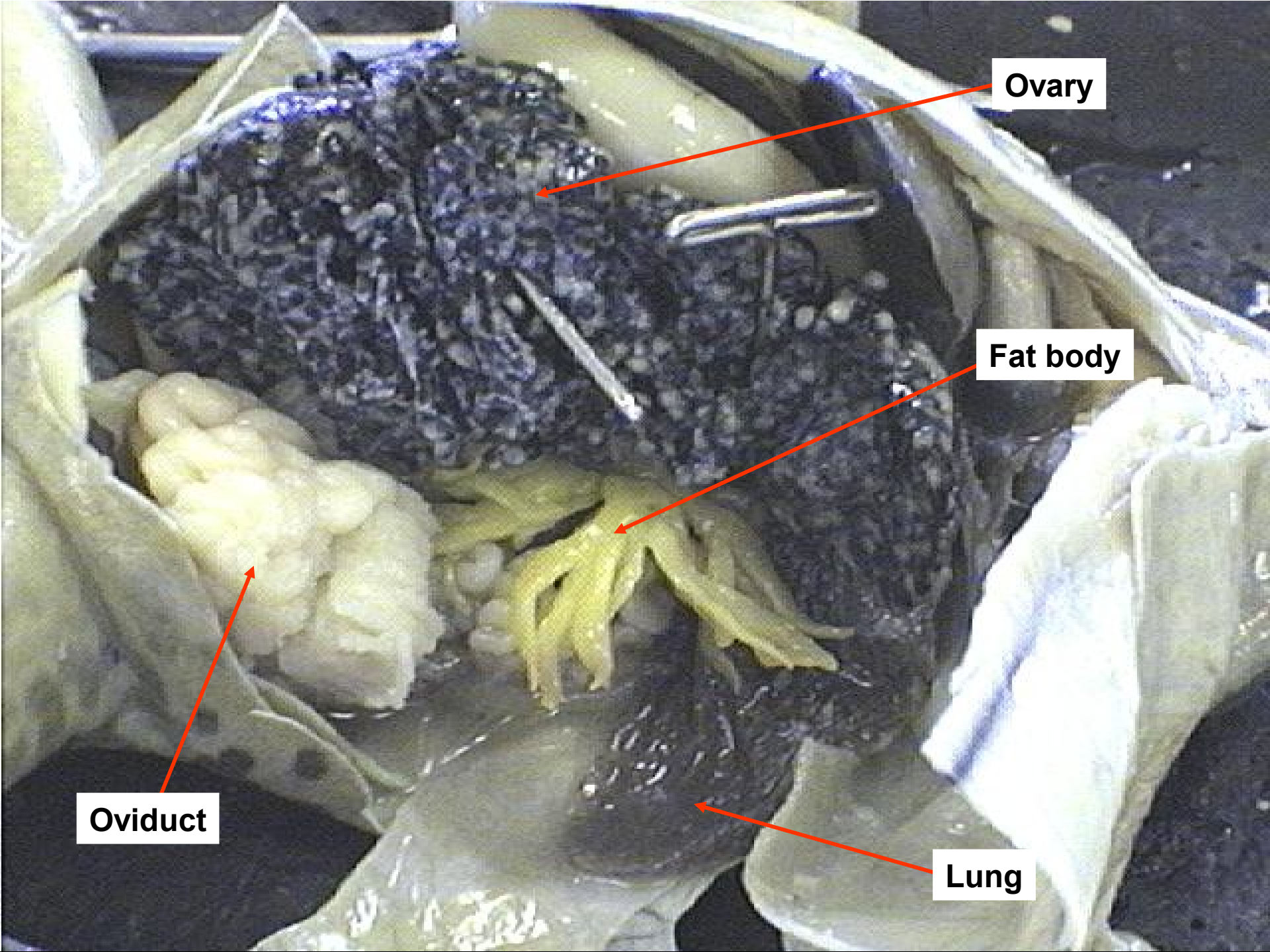

Ovary

Fat body

Oviduct

Lung



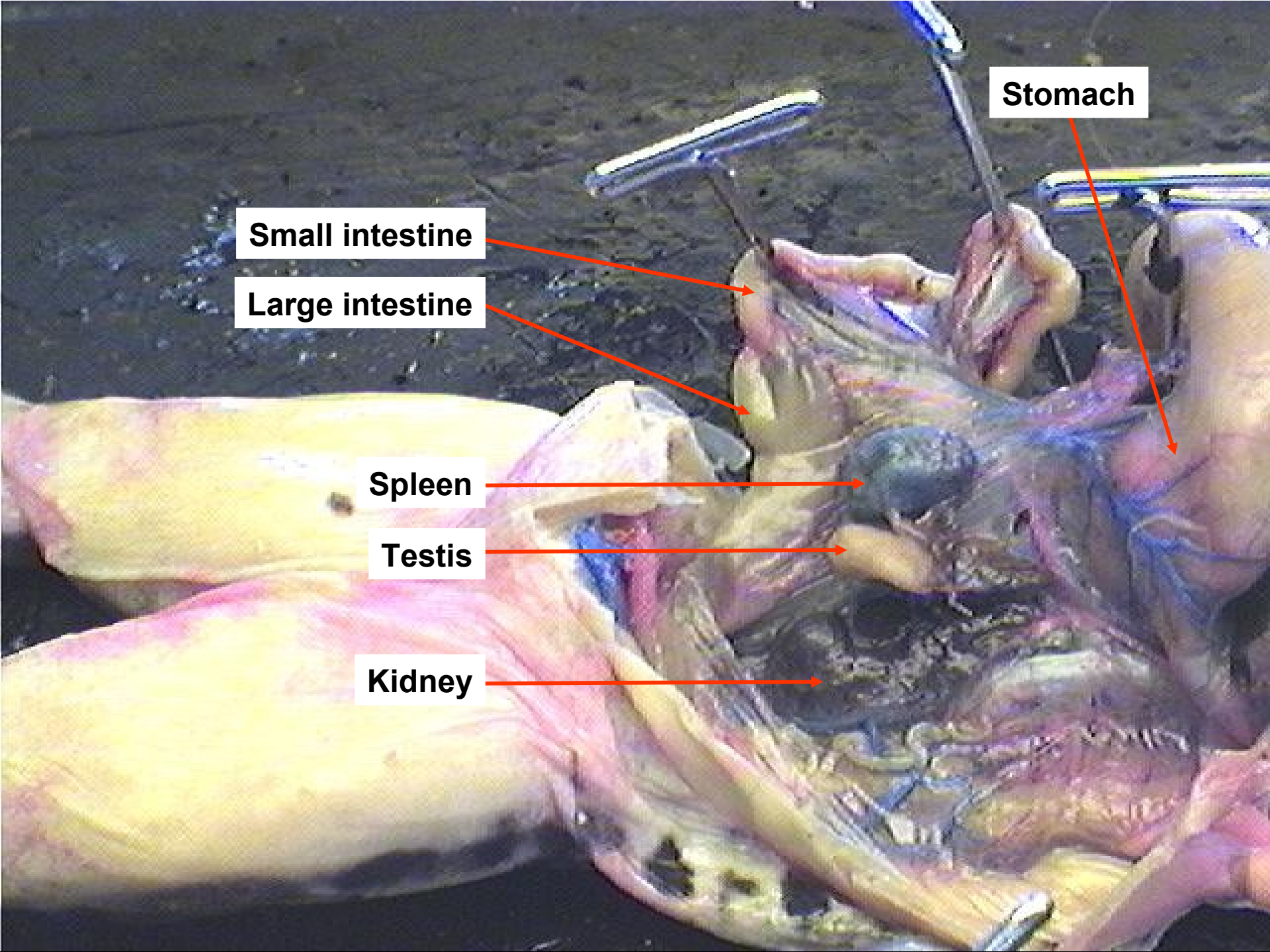

**Stomach**

**Small intestine**

**Large intestine**

**Spleen**

**Testis**

**Kidney**



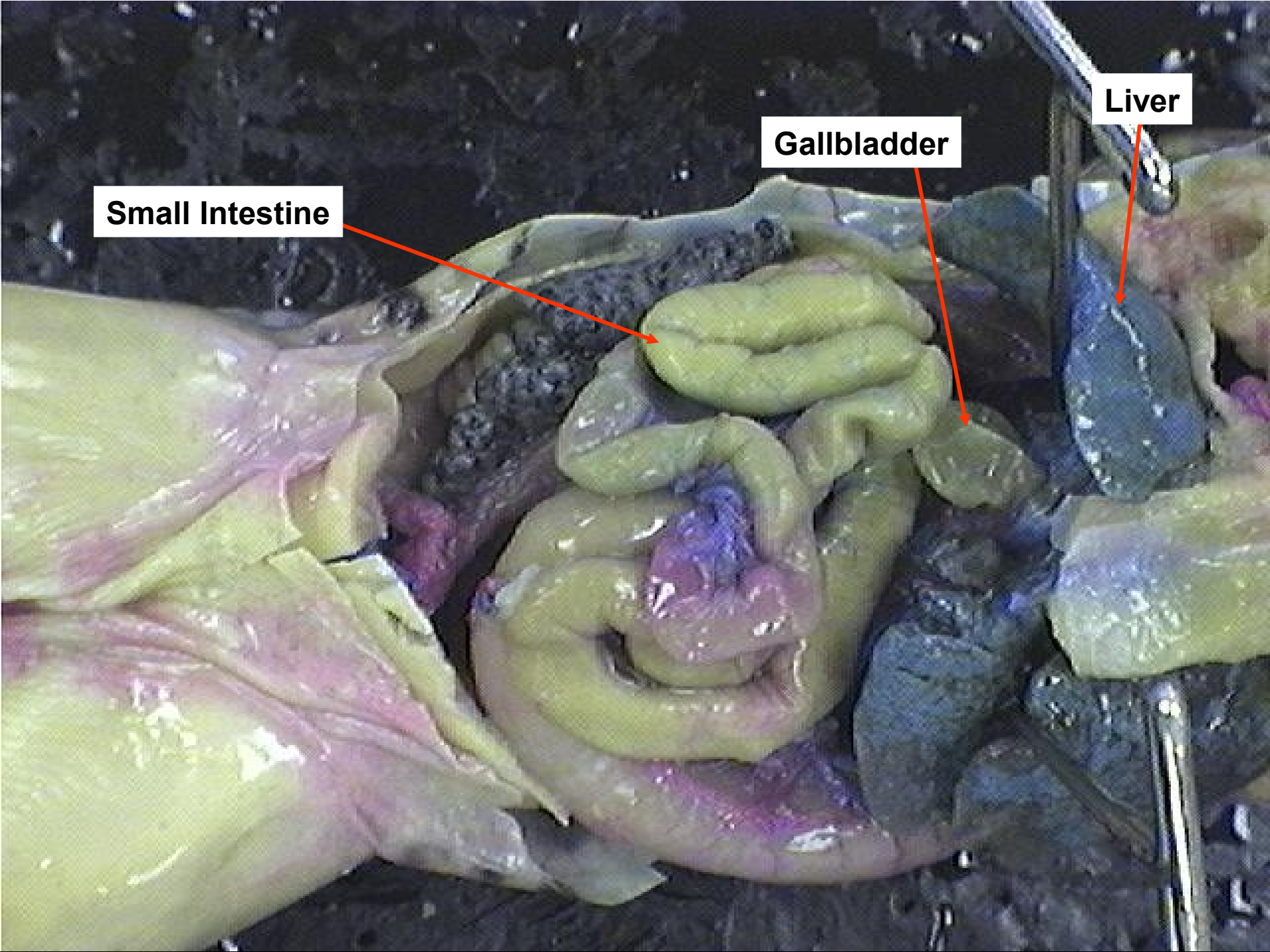

**Small Intestine**

**Gallbladder**

**Liver**



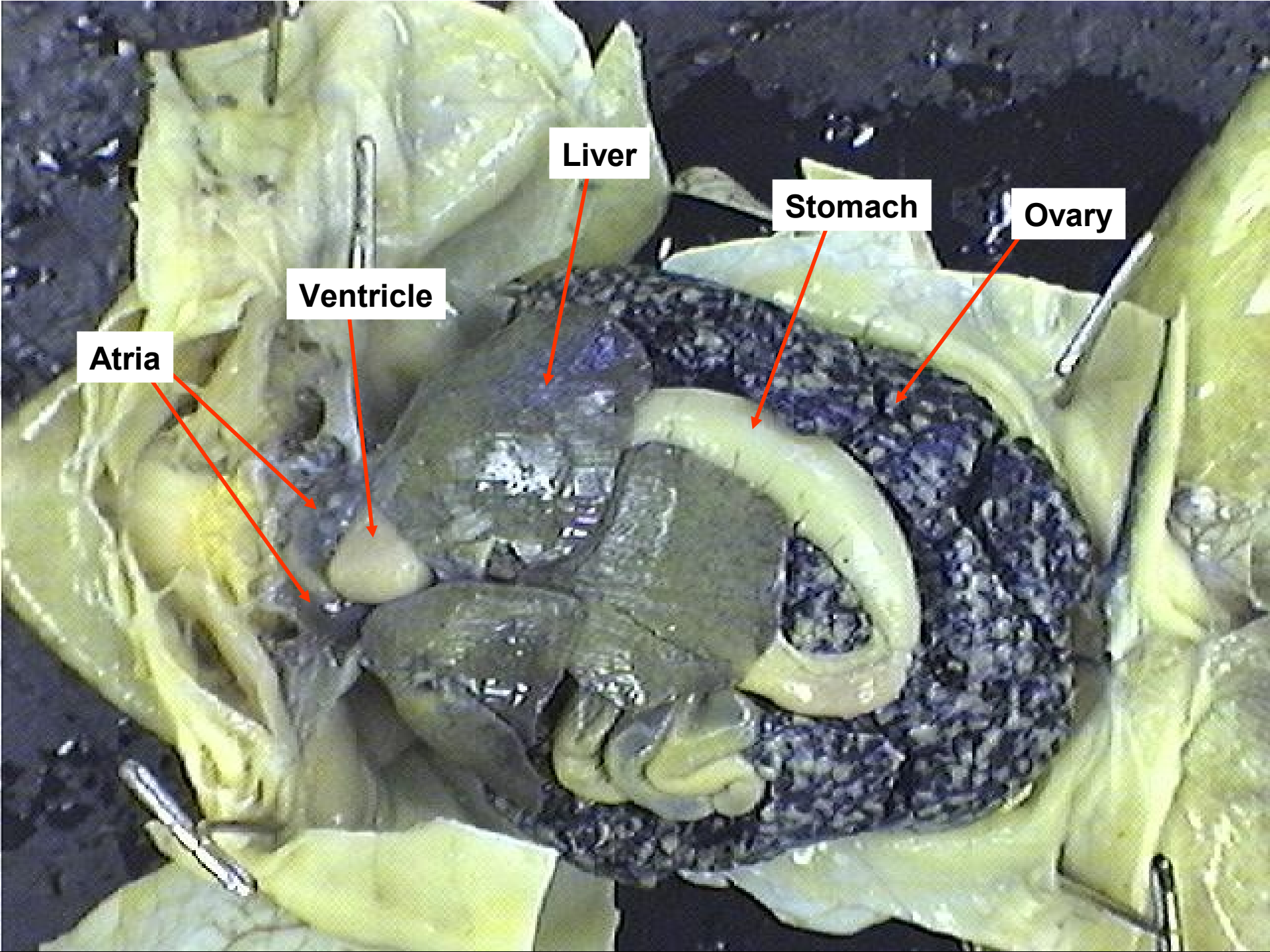

**Liver**

**Stomach**

**Ovary**

**Ventricle**

**Atria**